

|                             |  |
|-----------------------------|--|
| Title                       | Treatment of bronchial airway obstruction using a rotating tip microdebrider: a case report.   |
| Authors                     | Kennedy, Marcus P.;Morice, Rodolfo C.;Jimenez, Carlos A.;Eapen, George A.  |
| Publication date            | 2007-03-26   |
| Original Citation           | Kennedy, M. P., Morice, R. C., Jimenez, C. A. and Eapen, G. A. (2007) 'Treatment of bronchial airway obstruction using a rotating tip microdebrider: a case report', Journal of Cardiothoracic Surgery, 2, 16 [4 pp]. doi: 10.1186/1749-8090-2-16  |
| Type of publication         | Article (peer-reviewed)  |
| Link to publisher's version | <a href="https://cardiothoracicsurgery.biomedcentral.com/articles/10.1186/1749-8090-2-16">https://cardiothoracicsurgery.biomedcentral.com/articles/10.1186/1749-8090-2-16</a> - 10.1186/1749-8090-2-16   |
| Rights                      | © 2007 Kennedy et al; licensee BioMed Central Ltd. This is an Open Access article distributed under the terms of the Creative Commons Attribution License ( <a href="http://creativecommons.org/licenses/by/2.0">http://creativecommons.org/licenses/by/2.0</a> ), which permits unrestricted use, distribution, and reproduction in any medium, provided the original work is properly cited. - <a href="http://creativecommons.org/licenses/by/2.0">http://creativecommons.org/licenses/by/2.0</a> |
| Download date               | 2023-05-05 06:53:29  |
| Item downloaded from        | <a href="http://hdl.handle.net/10468/8465">http://hdl.handle.net/10468/8465</a>  |



# UCC

**University College Cork, Ireland**  
Coláiste na hOllscoile Corcaigh

Case report

Open Access

## Treatment of bronchial airway obstruction using a rotating tip microdebrider: a case report

Marcus P Kennedy\*, Rodolfo C Morice, Carlos A Jimenez and George A Eapen

Address: Department of Interventional Pulmonology, University of Texas MD Anderson Cancer Center, Houston, Texas, USA

Email: Marcus P Kennedy\* - [mpkenned@mdanderson.org](mailto:mpkenned@mdanderson.org); Rodolfo C Morice - [rcmorice@mdanderson.org](mailto:rcmorice@mdanderson.org);

Carlos A Jimenez - [cajimenez@mdanderson.org](mailto:cajimenez@mdanderson.org); George A Eapen - [gaeapen@mdanderson.org](mailto:gaeapen@mdanderson.org)

\* Corresponding author

Published: 26 March 2007

Received: 21 November 2006

*Journal of Cardiothoracic Surgery* 2007, **2**:16 doi:10.1186/1749-8090-2-16

Accepted: 26 March 2007

This article is available from: <http://www.cardiothoracicsurgery.org/content/2/1/16>

© 2007 Kennedy et al; licensee BioMed Central Ltd.

This is an Open Access article distributed under the terms of the Creative Commons Attribution License (<http://creativecommons.org/licenses/by/2.0>), which permits unrestricted use, distribution, and reproduction in any medium, provided the original work is properly cited.

### Abstract

**Background:** Central airway obstruction is a common complication of lung cancer. The microdebrider is a new device available for treatment of central airway obstruction.

**Case Description:** We report a case a 59-yr-old male with T3N2M1 non-small cell lung cancer with malignant distal left mainstem obstruction treated successfully with a novel elongated rotating tip microdebrider via rigid bronchoscopy with sufficient length to reach distal bronchial lesions.

**Discussion and Conclusion:** The microdebrider is an excellent addition to the spectrum of interventions available for the management of central airway obstruction with advantages including accuracy and immediate removal of debris without a need for separate suctioning or limitation in oxygenation.

### Background

The microdebrider is a recent addition to the armamentarium available to the interventional bronchoscopist for central airway occlusion, following the successful application of laryngeal microdebriders for over a decade [1-3]. However, limitations of the microdebrider include maneuverability and length (37 cms) which limits use to the trachea and proximal main-stem bronchi. We report a case of malignant distal left main-stem obstruction treated with a new elongated rotating tip microdebrider (45 cms) via rigid bronchoscopy with sufficient length to reach distal bronchial lesions.

### Case Description

A 53-yr-old male with T3N2M1 non-small cell left upper lobe lung cancer with bilateral brain metastases diagnosed

one-month prior was referred for management of dyspnea and hemoptysis. The patient had noted a dramatic increase in dyspnea over the prior 3 days. Past medical history was unremarkable and he had a negative smoking history.

Physical exam revealed reduced breath sounds in the left lower zone. Chest x-ray demonstrated a left hilar mass with loss of volume and post obstructive pneumonia in the left lower lobe (Figure 1a). Axial Computed tomography (CT) angiogram of the chest also revealed multiple segmental and subsegmental pulmonary emboli and the patient was admitted for anticoagulation with low molecular weight heparin (enoxaparin). The CT study also confirmed total occlusion of the left mainstem bronchus by a tumor invading from the left hilum (Figure 1b).

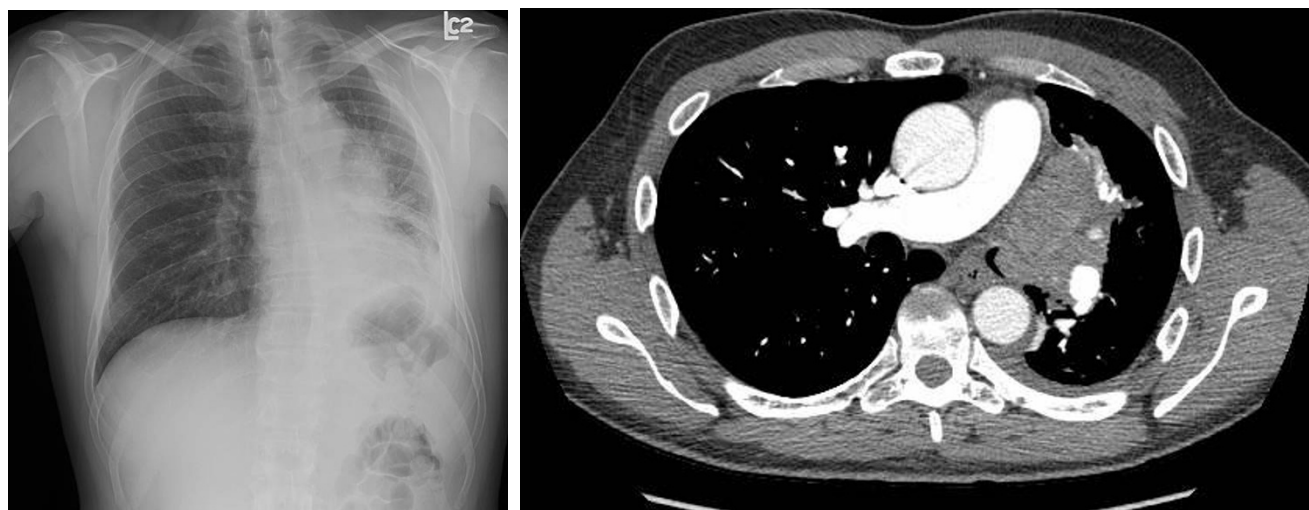

**Figure 1**

**a** Posterior anterior chest x-ray of 57-yr-old male with T3N2M1 non-small cell lung cancer demonstrates a left hilar mass with loss of volume and/or post obstructive pneumonia in the left lower lobe. **b** Axial computed tomography chest angiogram demonstrates total occlusion of the left mainstem bronchus by a tumor invading from the left hilum.

After two days of anticoagulation, rigid bronchoscopy was performed using an Efer-Dumon rigid bronchoscope. Normal vocal cords, trachea, carina and right bronchial tree were confirmed. A large endobronchial lesion with complete occlusion of the left mainstem bronchus was identified (Figure 2a). After an unsuccessful attempt to pass the lesion using a pediatric video bronchoscope, debulking was attempted using a combination of polypectomy snare and electrocautery. There was still 100% obstruction of the airway from the residual tumor and therefore the ERBE argon plasma electrocoagulator® (APC) was utilized to devitalize the tissue. The devitalized tissue was then debulked using the Straightshot® microdebrider with rotating tip (Figures 2b, 3) and the bevel of the rigid bronchoscope. The length of the microdebrider is 45 cm and outer diameter is 4 mm. The rotating tip is controlled by a fly-wheel on the hand-piece, which allows for better maneuverability and is angled at 12 degrees providing better visualization. The blade was serrated and an oscillator mode was used at 1000–1200 RPMs. In this manner the left main stem was recanalized and the channel was opened into the left lower lobe bronchus. Hemostasis was achieved using a combination of suction and APC with less than 20cc blood loss. Visual examination revealed that there was some degree of extrinsic compression in the left lower lobe bronchus as well; however, the superior segment bronchus and the basal segmental bronchi were noted to be patent. Post procedure residual obstruction in the left main stem bronchus was estimated at less than 20%. Since the left upper lobe had been completely replaced by tumor, a guidewire was then placed into the left lower lobe bronchus and a 4 cm × 14 mm cov-

ered nitinol self-expandable metal stent was placed over the guidewire under direct vision into the left lower lobe bronchus. The stent was deployed under direct vision and adjusted in terms of its position using rat-tooth forceps. At the end of optimal positioning, the distal aspect of the stent was noted to be just inside the left lower lobe basal segmental bronchus with the superior segment being ventilated through the uncovered portion of the stent. The proximal aspect of the stent was noted in the left main stem bronchus well above the proximal extent of the tumor (Figure 2c). Follow-up chest x-ray (Figure 4) revealed aeration of the left lower lobe with resolution of dyspnea and hemoptysis.

### Discussion and Evaluation

Approximately 20–30% of patients with lung cancer will develop airway obstruction and therefore the management of airway obstruction is a vital component of the services provided by an interventional pulmonology program [4]. Many modalities are currently available, the majority of which rely on thermal injury to the targeted area. These techniques include electrocautery, argon plasma coagulation, cryotherapy, laser therapy, brachytherapy and photodynamic therapy, each with their own advantages and disadvantages [5]. Disadvantages of thermal modalities as a group include uncontrolled thermal injury to normal tissue with complications such as perforation and fistula, limitation of inspired oxygen concentration because of the risk of endobronchial fire and the need for separate suction devices, which requires intermittent removal of the thermal device from the bronchoscope with prolongation of the procedure.

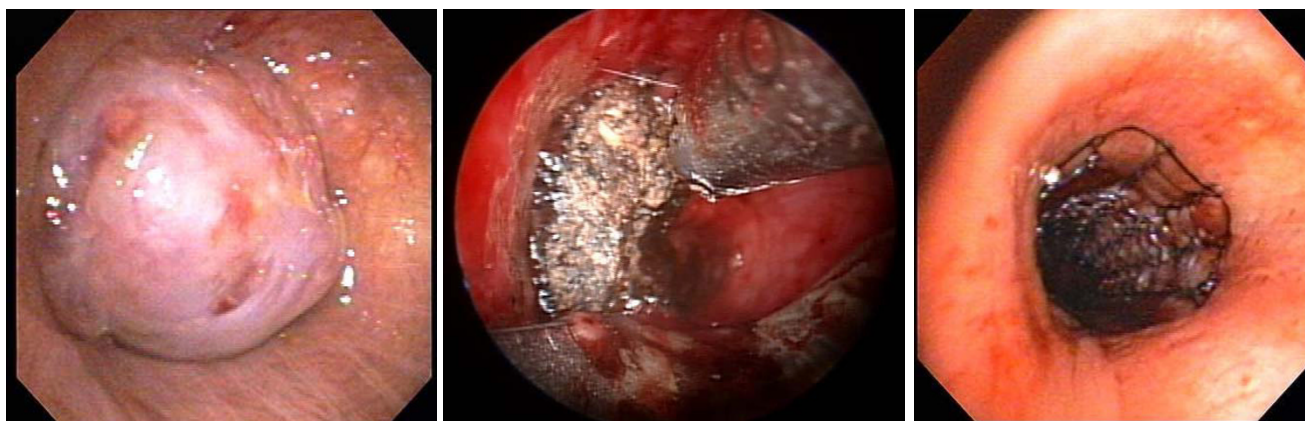

**Figure 2**

**a** Videobronchoscopy image demonstrates distal left mainstem bronchus occlusion. **b** Videobronchoscopy image demonstrates debriement of malignant distal mainstem occlusion with the rotating tip tracheal microdebrider after argon plasma coagulation. **c** Videobronchoscopy image demonstrates a nitinol self-expandable metal stent in the previously occluded left mainstem bronchus.

**Figure 3**

The rotating tip tracheal microdebrider.

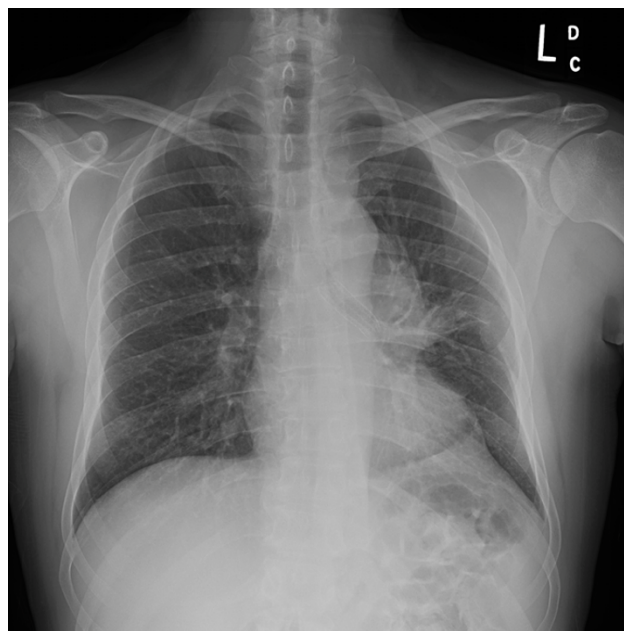

**Figure 4**

Posterior anterior chest x-ray demonstrates satisfactory stent placement with re-expansion of the left lower lobe.

Microdebriders accomplish debridement using a powered rotating blade coupled with suction allowing rapid removal of debris. To date, microdebriders have been used primarily in sinus surgery and advantages include rapid accurate debridement with maintenance of vision because of instantaneous removal of blood and debris through integrated suction [6]. Subsequently, microdebriders were designed for the management of laryngotracheal carcinoma with successful debridement and avoidance of tracheotomy [2]. Tracheal blades were subsequently designed up to 37 cm in length and allowed access to tracheal lumen and proximal mainstem and a retrospective analysis of 23 patients highlighted successful treatment of tracheal granulation tissue, idiopathic subglottic stenosis and malignant disease [1]. The novel device used in this case report has a number of advantages over prior microdebrider devices. The added length (8 cm) allows access to distal bronchial lesions. The rotating tip allows better maneuverability and precision, reducing the possibility of debriding normal tissue.

It is unclear presently what modality is superior for the treatment of central airway obstruction. Approaches depend on the lesion involved and operator preference and experience. We agree with other authors that microdebridement is useful when precision is essential; especially where high flow oxygen is required [1]. A comparison of microdebrider bronchoscopy to thermal modalities to identify the best strategy for the management of central airway obstruction will be difficult, because of the difficulty of designing blinded randomized controlled trials in this critically ill population. In fact, this case highlights the benefit of using multiple modalities to treat central airway obstruction. The limitations of one modality (bleeding and damage of tissue for pathological inspection with microdebridement) can often be overcome by combining various therapeutic options.

## Conclusion

In conclusion, this case report details the successful management of a distal left mainstem obstructing malignant lesion with a combination of therapies including a novel elongated microdebrider with rotating tip. Prospective trials are required to identify specific indications for this therapy along with long-term outcomes in the management of central airway obstruction.

## Abbreviations

CT = computed tomography

## Competing or Financial interests

The author(s) declare that they have no competing interests.

## Acknowledgements

The authors wish to acknowledge that the microdebrider device and image was supplied by Medtronic, Jacksonville, Florida.

## References

1. Lunn W, Garland R, Ashiku S, Thurer RL, Feller-Kopman D, Ernst A: **Microdebrider bronchoscopy: a new tool for the interventional bronchoscopist.** *Ann Thorac Surg* 2005, **80**:1485-8.
2. Simoni P, Peters GE, Magnuson JS, Carroll WR: **Use of the endoscopic microdebrider in the management of airway obstruction from laryngotracheal carcinoma.** *Ann Otol Rhinol Laryngol* 2003, **112**:11-3.
3. Reed AL, Flint R: **Emerging Role of Powered Instrumentation in Airway Surgery.** *Curr Opin Otolaryngol Head Neck Surg* 2001, **9**:387-392.
4. Ginsberg RJ, Vokes EE, Ruben A: **Non-small cell Lung Cancer.** In *Cancer, principles and practices of oncology* 5th edition. Edited by: DeVita VT, Hellman S, Rosenberg SA. Philadelphia: Lippincott-Raven; 1997:858-911.
5. Ernst A, Feller-Kopman D, Becker H, Mehta AC: **Central airway obstruction.** *Am J Respir Crit Care Med* 2004, **169**:1278-97.
6. Kennedy DW, Kennedy EM: **Endoscopic sinus surgery.** *AORN J* 1985, **42**:932-6.

Publish with **BioMed Central** and every scientist can read your work free of charge

"BioMed Central will be the most significant development for disseminating the results of biomedical research in our lifetime."

Sir Paul Nurse, Cancer Research UK

Your research papers will be:

- available free of charge to the entire biomedical community
- peer reviewed and published immediately upon acceptance
- cited in PubMed and archived on PubMed Central
- yours — you keep the copyright

Submit your manuscript here:  
[http://www.biomedcentral.com/info/publishing\\_adv.asp](http://www.biomedcentral.com/info/publishing_adv.asp)

