


Title	Coexistent sarcoidosis and lymphangioleiomyomatosis in a patient with cystic lung disease
Authors	Cullivan, Sarah;De La Harpe Golden, Peter;Doyle, Deirdre;Doddakula, Kishore Kumar;Burke, Louise;Murphy, Desmond M.
Publication date	2019
Original Citation	Cullivan, S., De La Harpe Golden, P., Doyle, D., Doddakula, K.K., Burke, L. and Murphy, D.M., 2019. Coexistent sarcoidosis and lymphangioleiomyomatosis in a patient with cystic lung disease. <i>Respirology case reports</i> , 7(2), (3pp.) e00389. DOI: 10.1002/rcr2.389
Type of publication	Article (peer-reviewed)
Link to publisher's version	<a href="https://onlinelibrary.wiley.com/doi/full/10.1002/rcr2.389">https://onlinelibrary.wiley.com/doi/full/10.1002/rcr2.389</a> - 10.1002/rcr2.389
Rights	© 2018 The Authors. <i>Respirology Case Reports</i> published by John Wiley & Sons Australia, Ltd on behalf of The Asian Pacific Society of Respirology. This is an open access article under the terms of the Creative Commons Attribution License, which permits use, distribution and reproduction in any medium, provided the original work is properly cited. - <a href="https://creativecommons.org/licenses/by/4.0/">https://creativecommons.org/licenses/by/4.0/</a>
Download date	2023-05-07 18:22:41
Item downloaded from	<a href="http://hdl.handle.net/10468/7883">http://hdl.handle.net/10468/7883</a>



**UCC**

**University College Cork, Ireland**  
Coláiste na hOllscoile Corcaigh

# Coexistent sarcoidosis and lymphangioleiomyomatosis in a patient with cystic lung disease

Sarah Cullivan<sup>1</sup> , Peter De La Harpe Golden<sup>2</sup>, Deirdre Doyle<sup>3</sup>, Kishore Kumar Doddakula<sup>4</sup>, Louise Burke<sup>2</sup> & Desmond Michael Murphy<sup>1</sup>

<sup>1</sup>Department of Respiratory Medicine, Cork University Hospital, Ireland.

<sup>2</sup>Department of Pathology, Cork University Hospital, Ireland.

<sup>3</sup>Department of Radiology, Cork University Hospital, Ireland.

<sup>4</sup>Department of Cardiothoracic Surgery, Cork University Hospital, Ireland.

## Keywords

Cystic lung disease, lymphangioleiomyomatosis, sarcoidosis.

## Correspondence

Sarah Cullivan, Department of Respiratory Medicine, Cork University Hospital, Wilton, Cork, Ireland. E-mail: sarah.cullivan@ucdconnect.ie

Received: 30 September 2018; Revised: 25 October 2018; Accepted: 31 October 2018; Associate Editor: Nicole Goh.

*Respirology Case Reports*, 7 (2), 2019, e00389

doi: 10.1002/rcr2.389

## Abstract

A 45-year-old lady presented acutely with pleuritic chest pain, haemoptysis, and dyspnoea. Her background was significant for a 1.4 cm renal angiomyolipoma, and she was an ex-smoker without any relevant family history. A computed tomography (CT) pulmonary angiogram was negative for a pulmonary embolism but demonstrated diffuse cystic change throughout both lungs. A bronchoscopy confirmed a normal endobronchial tree, and pulmonary function tests demonstrated moderate airways obstruction, with reversibility and a normal diffusion capacity for carbon monoxide (DLCO). A video-assisted thoracoscopic surgery (VATS) lung biopsy showed non-caseating granulomas, and serum angiotensin converting enzyme (ACE) was elevated consistent with a diagnosis of pulmonary sarcoidosis. Further sectioning indicated focal areas that stained positive for Human Melanoma Black 45 (HMB-45), confirming lymphangioleiomyomatosis (LAM). A diagnosis of cystic lung disease secondary to coexistent sarcoidosis and LAM was made.

## Introduction

This is an interesting case of coexistent lymphangioleiomyomatosis (LAM) and pulmonary sarcoidosis in a 45-year-old lady. This case highlights important clinical, radiological, and physiological features of both conditions and suggests a potential shared disease mechanism.

## Case Report

A 45-year-old lady was admitted with acute pleuritic chest pain, haemoptysis, and dyspnoea. Her background was significant for a 1.4 cm left renal angiomyolipoma, myofascial pain syndrome, and depression. Regular medications included a combination umeclidinium and vilanterol inhaler and escitalopram. She was an ex-smoker, with a 5 pack-year history, and denied any relevant family history or occupational exposures. A computed tomography (CT) pulmonary angiogram was performed on admission.

This was negative for a pulmonary embolism but demonstrated diffuse, well-circumscribed cystic change throughout both lungs, with no zonal predominance. Small foci of ground-glass change were noted to be interspersed between the cysts. There were no associated parenchymal nodules or lymphadenopathy (Fig. 1). She was treated for a lower respiratory tract infection and subsequently referred to a tertiary centre for further assessment.

On review, she reported modified medical research council (mMRC) grade 2 dyspnoea at baseline. A bronchoscopy demonstrated a normal tracheobronchial tree, and a bronchoalveolar lavage was auramine stain and tuberculosis culture negative. Autoimmune serology was also unremarkable. Pulmonary function tests demonstrated forced expiratory volume in 1 second (FEV<sub>1</sub>) of 1.79 L (62%), forced vital capacity (FVC) of 2.33 L (70%), a positive bronchodilator response of 390 mL (23%), and a normal DLCO. A diagnosis of tuberous sclerosis-associated LAM was subsequently suspected based on a history of a





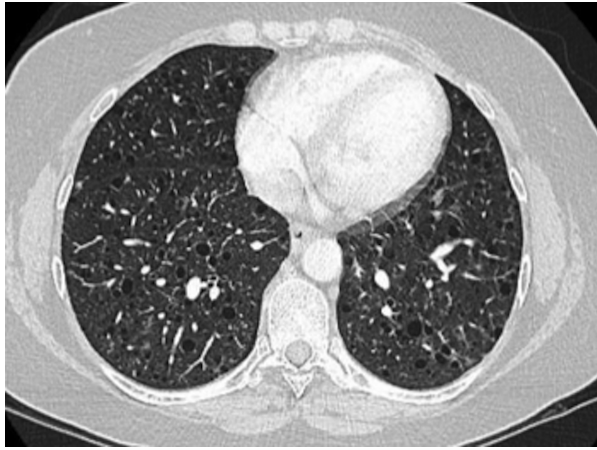

**Figure 1.** A 45-year-old lady presents with acute dyspnoea. Computed tomography (CT) pulmonary angiogram demonstrates multiple bilateral cysts that are evenly distributed throughout the pulmonary parenchyma. Ground-glass nodules were noted; there were no solid parenchymal nodules or lymphadenopathy.

renal angiomyolipoma and the presence of cortical tubers on a screening magnetic resonance imaging (MRI) brain, and a lung biopsy was requested for confirmation. This initially demonstrated predominantly non-caseating granulomas. She was also subsequently found to have an elevated serum ACE of 68 U/L (reference range 0–45 U/L). A diagnosis of pulmonary sarcoidosis was made. Further biopsy sectioning demonstrated focal areas of positive HMB-45 staining, confirming LAM (Fig. 2). A diagnosis of cystic

lung disease secondary to coexistent sarcoidosis and LAM was established.

Our patient was switched to an inhaled corticosteroid and long-acting beta agonist given reversibility on spirometric testing and is monitored closely in the respiratory outpatient department. At present, she is not prescribed targeted therapy for sarcoidosis or LAM and remains clinically stable from a respiratory perspective.

## Discussion

This case describes an incidental finding of coexistent LAM and sarcoidosis in a female patient. LAM is an orphan lung disease that classically effects females of child-bearing age and may result in progressive cystic lung disease and respiratory failure. It can occur sporadically or in association with tuberous sclerosis complex (TSC), and both are characterized by mammalian target of rapamycin (mTOR) dysregulation [1]. Alternatively, the incidence of pulmonary sarcoidosis is highly variable and is associated with a diverse clinical course and prognosis [2]. The priority in this case was to ascertain if abnormal clinical, physiological, and radiological parameters were secondary to LAM, sarcoidosis, cigarette smoking, asthma, or a combination of all four as this will have important implications for future therapeutic choices if her respiratory disease progresses.

Imaging in LAM typically demonstrates multiple, thin-walled cysts with no significant zonal predominance as described in this case [1]. Cystic lung disease can also



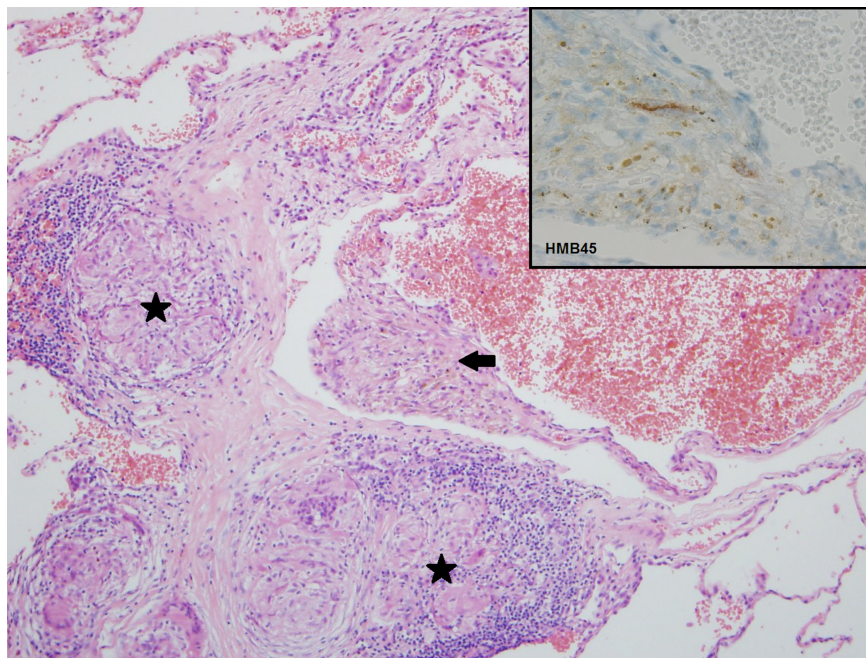

**Figure 2.** A 45-year-old lady presents with acute dyspnoea. Right upper lobe biopsy demonstrates multiple thin-walled cysts. Areas of smooth muscle proliferation that stain focally positive for HMB-45 are noted (arrow), which is diagnostic of lymphangioleiomyomatosis. Superimposed non-necrotizing granulomatous inflammation (stars) is present in a lymphatic distribution, consistent with pulmonary sarcoidosis.

occur in sarcoidosis; however, this is not common and usually occurs in the upper and hilar zones in the context of advanced fibrosis [2]. Therefore, cystic lung disease in this case is presumed primarily due to LAM given classical radiological features. Regarding treatment options, sirolimus, an mTOR inhibitor, is recommended for patients with LAM and an FEV<sub>1</sub> less than 70% predicted or declining lung function [3]. Obstructive spirometry in this case is potentially confounded by a prior smoking history or coexistent asthma. Therefore, we elected to commence inhaler therapy, monitor regularly, and subsequently commence sirolimus if there is any subsequent deterioration. Interestingly, there are cases of LAM and sarcoidosis overlap in the literature and emerging data to suggest a shared pathological mechanism between the two conditions [4,5]. It is hypothesized that dysregulation of the mTOR pathway could also play an important role in the pathogenesis of sarcoidosis [6]. Early data suggest that dysregulated mTOR signalling is implicated in macrophage granuloma formation and sarcoidosis progression [7]. Currently, there is inadequate available data to recommend mTOR inhibitor therapy in other respiratory conditions, and additional research is required to clarify the role of these agents.

Finally, this case reinforces the persistent utility of lung biopsy and pathology in cases of cystic lung disease. While serological markers such as serum vascular endothelial growth factor D (VEGF-D) are highly specific and sensitive for LAM when available, if there is any clinical doubt, then lung biopsy should be considered [3]. Importantly, the diagnosis of sarcoidosis was made post-lung biopsy and was not suspected prior to this.

This is an interesting case of coexistent LAM and sarcoidosis and complements existing data that suggest a link between mTOR dysregulation and pulmonary sarcoidosis.

## Disclosure Statement

Appropriate written informed consent was obtained for publication of this case report and accompanying images.

## Acknowledgments

We acknowledge Andrew Nicholson, honorary professor of respiratory pathology, National Heart and Lung Institute, Imperial College London, who reviewed the histopathology specimens and was very helpful in reaching the ultimate diagnosis.

## References

1. Xu KF, and Lo BH. 2014. Lymphangioleiomyomatosis: differential diagnosis and optimal management. *Ther. Clin. Risk Manag.* 10:691–700.
2. Criado E, Sanchez M, Ramirez J, et al. 2010. Pulmonary sarcoidosis: typical and atypical manifestations at high-resolution CT with pathologic correlation. *Radiographics* 30: 1567–1586.
3. McCormack FX, Gupta N, Finlay GR, et al. 2016. ATS/JRS committee on lymphangioleiomyomatosis. Official American Thoracic Society / Japanese Respiratory Society Clinical Practice Guidelines: lymphangioleiomyomatosis diagnosis and management. *Am. J. Respir. Crit. Care Med.* 194:748–761.
4. Huml JP, Borkgren MW, Henley LB, et al. 1991. Pulmonary lymphangioleiomyomatosis associated with pulmonary parenchymal, hilar, and mediastinal Noncaseating granulomas. *Chest* 100:1726–1728.
5. Tarjan G, Kim GJ, and Haroon Al Rasheed MR. 2016. Renal Angiomyolipoma with sarcoid granulomas: report of a unique case. *Int. J. Surg. Pathol.* 24:253–256.
6. Di Marco F, Palumbo G, Terraneo S, et al. 2017. Lymphangioleiomyomatosis, multifocal micronodular pneumocyte hyperplasia, and sarcoidosis: more pathological findings in the same chest CT, or a single pathological pathway? *BMC Pulm. Med.* 17:107.
7. Linke M, Pham HT, Katholnig K, et al. 2017. Chronic signalling via the metabolic checkpoint kinase mTORC1 induces macrophage granuloma formation and marks sarcoidosis progression. *Nat. Immunol.* 18:293–302.