

Title	Proliferative myositis of the Latissimus Dorsi presenting in a 20-year-old male athlete
Authors	McHugh, Nathaniel;Tevlin, R.;Beggan, C.;Ryan, D. J.;Larkin, J.;Moloney, Fiachra;Bennett, Michael W.
Publication date	2017-08-01
Original Citation	McHugh, N., Tevlin, R., Beggan, C., Ryan, D., Larkin, J., Moloney, F., Bennett, M. and Kelly, J. (2017) 'Proliferative myositis of the latissimus dorsi presenting in a 20-year-old male athlete', Irish Medical Journal, 110(7), 605 (6pp). doi: 10147/622530
Type of publication	Article (peer-reviewed)
Link to publisher's version	10147/622530
Rights	© 2017, Irish Medical Journal. All rights reserved.
Download date	2026-09-22 08:30:37
Item downloaded from	https://hdl.handle.net/10468/5888



[This Month](#)

[Archive](#)

[Subscribe](#)

[For Authors](#)

[About Us](#)

[My CPD](#)

[Hosted Content](#)

[Home](#)

Proliferative myositis of the latissimus dorsi presenting in a 20-year-old male athlete

N Mc Hugh¹, R Tevlin¹, C Beggan², D J. Ryan³, J Larkin⁴, F Moloney³, M W. Bennett², J Kelly¹

¹Department of Plastic and Reconstructive Surgery, Cork University Hospital, Wilton, Cork, Ireland

²Department of Histopathology, Cork University Hospital, Wilton, Cork, Ireland

³Department of Radiology, Cork University Hospital, Wilton, Cork, Ireland

⁴University College Cork School of Medicine, Cork University Hospital, Wilton, Cork, Ireland

Abstract

We describe the case of a 20-year-old rower presenting with an uncommon condition of Proliferative Myositis (PM) affecting the Latissimus Dorsi (LD). PM is a rare, benign tumour infrequently developing in the upper back. Its rapid growth and firm consistency may mistake it for sarcoma at presentation. Therefore, careful multidisciplinary work-up is crucial, and should involve appropriate radiological and histopathological investigations. Here, we propose the aetiology of LD PM to be persistent myotrauma induced by repetitive rowing motions. Symptoms and rate of progression ultimately determine the management which includes surveillance and/or conservative resection. There have been no documented cases of recurrence or malignant transformation.

Introduction

Proliferative Myositis (PM) is a rare, benign tumour easily mistaken for sarcoma at presentation. Here, we propose that LD PM developed following repetitive rowing-induced myotrauma in a young male.

Case Report

A 20-year-old male presented with an unresolving, tender subcutaneous mass on his chest wall of sudden development five months prior. Overlying skin unchanged. No history of trauma. However, the patient described rowing competitively in the previous months. No systemic disturbances. Clinical examination revealed a firm, discrete, deeply-seated solitary 2cm mass attached to underlying LD but untethered to overlying skin. Ultrasound demonstrated an intramuscular mass, warranting further imaging. MRI subsequently visualised a poorly-defined 29x19x12mm mass within the LD, abutting superficial fascia but with no subcutaneous fat extension (Figure 1). T2-weighted sequencing hyper-intensified the lesion, indicating oedematous tissue. An urgent trucut biopsy was obtained to diagnose/out-rule suspected sarcoma.

Fig 1: MRI characteristics of right Latissimus Dorsi lesion; Multiplanar sequences of the right chest wall were obtained using a body coil pre- and post-administration of intravenous gadolinium on a 1.5 Tesla MRI scanner (GE). Following the administration of intravenous gadolinium, axial T1 FSE acquisition demonstrates a 29mm x 19mm x 12mm area of poorly defined enhancement within the superficial aspect of the right Latissimus Dorsi muscle (arrow). The lesion extends to the superficial fascia but does not extend through it into the subcutaneous fat



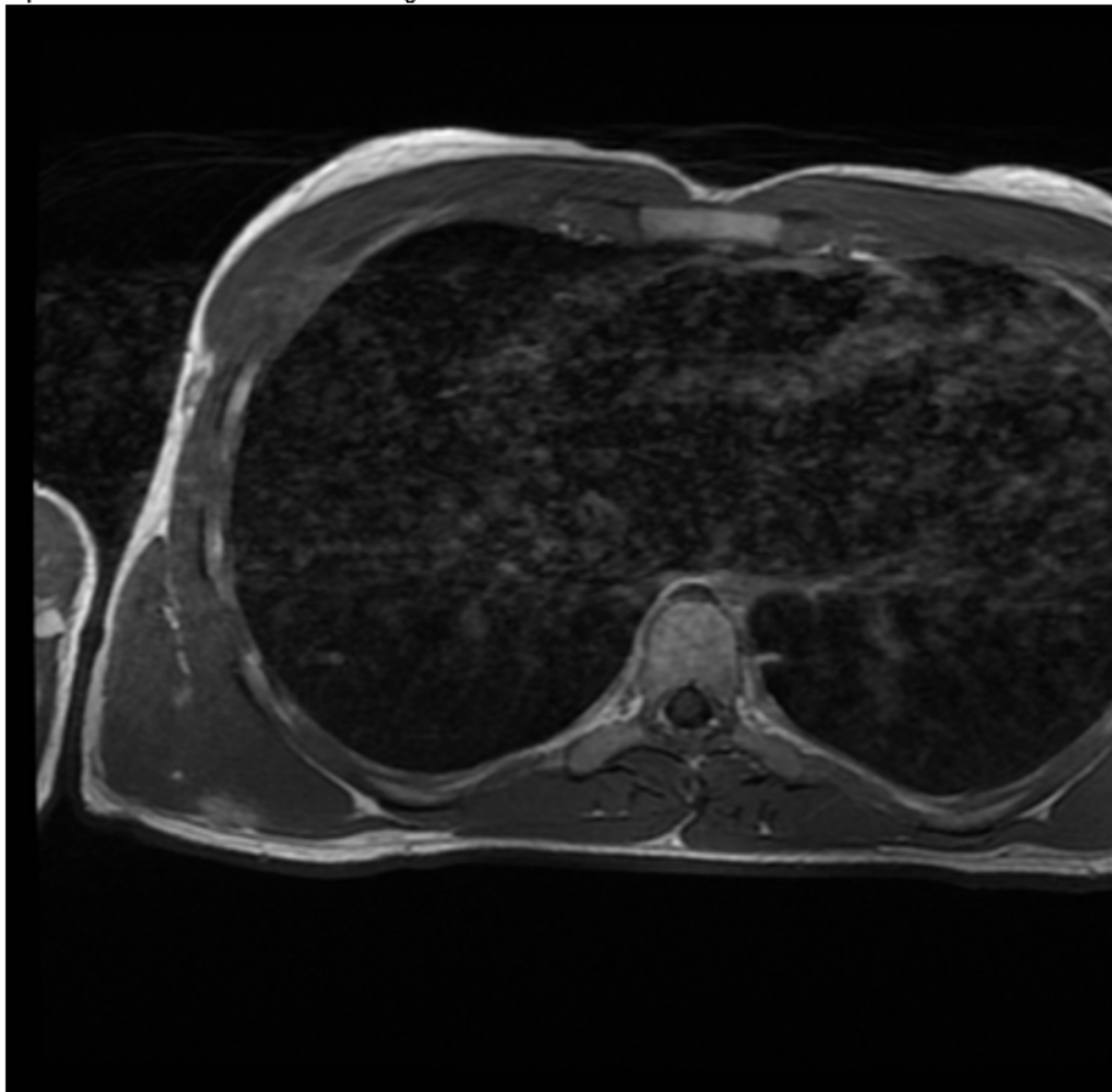

Histopathological examination revealed irregular cores of fibroconnective tissue displaying a spindle cell proliferation. The cells were plump, uniform and spindle to stellate without significant nuclear pleomorphism/atypia. Admixed was a population of ganglion-like giant cells with abundant basophilic cytoplasm, eccentric vesicular nuclei and prominent nucleoli (Figure 2). High power magnification demonstrated the co-existence of spindle and stellate fibroblasts and ganglion-like myofibroblasts. Spindle cells were CD68(+) and smooth muscle antigen(+) (supporting a fibroblastic process) and negative for desmin, beta-catenin and s100. Therefore, sarcoma or desmoid-type fibromatosis was unlikely. The constellation of findings was consistent with PM.

Figure 2. Histopathological findings of right latissimus dorsi lesion (Trucut biopsy)
 Low power magnification (x40) showing irregular cores of fibroconnective tissue displaying a spindle cell proliferation with variable cellularity. The cells are plump, uniform and spindle to stellate without significant nuclear pleomorphism or atypia. Admixed is a population of ganglion like giant cells with abundant basophilic cytoplasm, eccentric vesicular nuclei and prominent nucleoli.



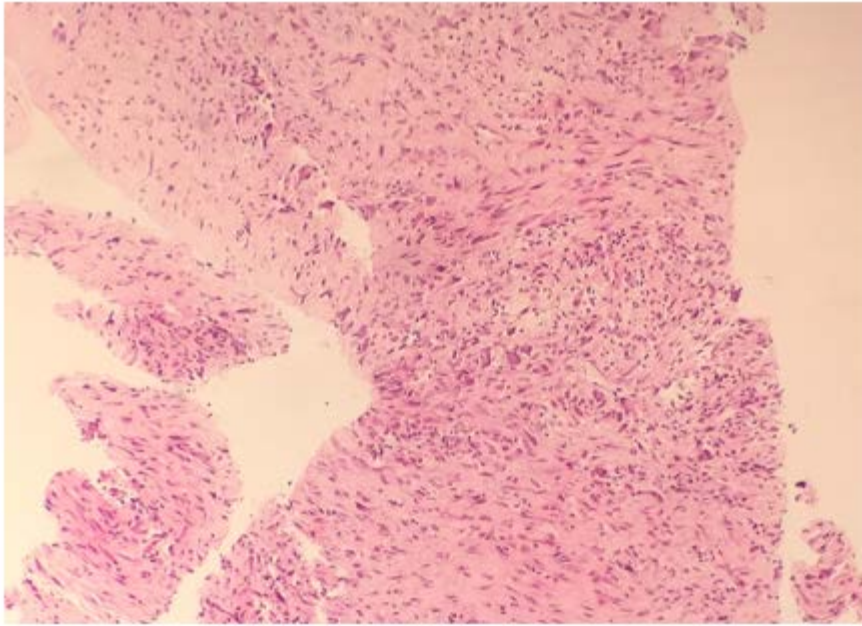

Discussion

PM is a rare, benign tumour easily confused with sarcoma at presentation due to its rapid growth within the skeletal muscle of predominantly middle-aged patients^{1,2}. The median age of onset is 50 years with males slightly more affected than females¹. Areas most commonly affected include the head, neck and upper extremities^{1,3}. The rapid growth is commonly painful, however, lymphadenopathy and inflammation are usually absent^{3,4}.

Although the aetiology of PM remains unknown, several theories have been proposed including muscular trauma²⁻⁵. Enzinger reported two cases discovered in mailmen who had complained of mailbag-induced muscle irritation preceding the development of the lesions¹. As mentioned, our patient was a competitive rower who sustained repeated strain on his LD, supporting this theory. Alternative theories include local ischemia and paracrine myopathy⁴.

Following thorough history and examination, radiographic investigations are warranted. Ultrasonography is a valuable initial approach⁴. Pathognomonic findings on ultrasound include what has been described as a "Scaffolding" pattern in which hypoechoic geometric lines within dense, hyperechoic muscle are visualised⁴. Additional imaging modalities include CT and MRI. A poorly demarcated intramuscular lesion with irregular borders is typically demonstrated by CT. MRI appearances vary according to sequence.

Hypointense/isointense lesions are generally demonstrated by T1-weighted sequencing whereas T2-weighted sequences may reveal strongly hyper-intensification. This is suggestive of inflammation⁵, as was the case with our patient.

Definitive diagnosis is made histopathologically. Tissue can be obtained by fine needle aspiration or incisional biopsy, aiming to visualise the characteristic "checkerboard" pattern of myofibroblasts infiltrating surrounding healthy muscle, ganglion-like basophilic giant cells and a lack of atypical mitosis^{3,4,5}. Macroscopically, the lesions are frequently poorly-demarcated, appearing as an area of white scar-like induration of muscle.¹ Diagnostically, PM falls within a spectrum of benign myofibroblastic tumour-like lesions, including modular fasciitis and proliferative fasciitis⁶.

Symptoms and rate of progression determine management of PM. Surveillance is the preferred option with reports suggesting PM tends to spontaneously regress, often with complete resolution achieved within months. If the tumour progresses, causes functional impairment or becomes cosmetically distressing, conservative surgical excision is recommended²⁻⁵. There is currently no role for radical resection as there have been no documented cases of recurrence or malignant transformation²⁻⁵.

Conflict of Interest:

The authors declare that there is no conflict of interests.

Correspondence:

Nathaniel Mc Hugh, Department of Plastic and Reconstructive Surgery, Cork University Hospital, Wilton, Cork, Ireland

References

1. Enzinger, F.M. & Dulcey, F. Proliferative myositis. Report of thirty-three cases. *Cancer* 20, 2213-2223 (1967).
2. Kunze, B., von Weyhern, C. & Kluba, T. Myositis proliferans: diagnosis and therapy of a pseudosarcomatous soft tissue lesion. *Musculoskeletal surgery* 95, 255-257 (2011).
3. Fauser, C., Nahrig, J., Niedermeyer, H.P. & Arnold, W. Proliferative myositis: a rare pseudomalignant tumor of the head and neck. *Archives of otolaryngology--head & neck surgery* 134, 437-440 (2008).
4. Colombo, J.R., Dagher, W. & Wein, R.O. Benign proliferative myositis of the sternohyoid muscle: review and case report. *American journal of otolaryngology* 36, 87-89 (2015).
5. Pagonidis, K., Raissaki, M. & Gourtsoyiannis, N. Proliferative myositis: value of imaging. *Journal of computer assisted tomography* 29, 108-111 (2005).
6. Kato, K., Ehara, S., Nishida, J. & Satoh, T. Rapid involution of proliferative fasciitis. *Skeletal radiology*

33, 300-302 (2004).

(P605)



[This Month](#) [Archive](#) [Subscribe](#) [For Authors](#) [About Us](#) [My CPD](#)
[Hosted Content](#) [Home](#)

Theme by Tyler Moore